

## of code

Received: 21.07.2022 Accepted: 03.02.2023

Published Online: 16.04.2024

### Original Investigation

DOI: 10.5137/1019-5149.JTN.41647-22.1

# Resection or Biopsy: The Efficacy of Different Surgical Approaches for Primary Central Nervous System Lymphoma

Yukun ZHANG<sup>1</sup>, Zongyue WANG<sup>2</sup>, Dongdong WANG<sup>3</sup>, Bo YU<sup>3</sup>, Jinkun WEN<sup>3</sup>, Shiwei HE<sup>1</sup>, Wei ZENG<sup>4</sup>, Cunzu WANG<sup>3</sup>

Corresponding author: Cunzu WANG 

■ neurosurgeonwang@126.com

#### **ABSTRACT**

**AIM:** To analyze the efficacy of surgical resection versus brain biopsy combined with postoperative chemotherapy for primary central nervous system lymphoma (PCNSL) and to discuss a clinically standardized treatment protocol.

**MATERIAL** and **METHODS:** Patients with a pathological diagnosis of PCNSL and subsequent chemotherapy between 2016 and 2021 at Northern Jiangsu People's Hospital were selected and divided into groups according to whether they underwent microsurgical resection or stereotactic needle biopsy. Statistical analyses were performed to compareefficacy and safety in the two groups.

**RESULTS:** A total of 21 patients with PCNSL were identified, of whom 12 underwent resection and 9 underwent diagnostic stereotactic biopsy only. Compared with the resection group, the biopsy group had a higher proportion of deep tumors (55.6% vs. 8.3%, p=0.016), and the mean intraoperative bleeding was significantly reduced (13.33  $\pm$  6.61 mL vs. 170.83  $\pm$  101.04 ml, p<0.001). In addition, the mean survival time of patients who died during the postoperative follow-up period was shorter (6.83  $\pm$  1.60 vs. 18.56  $\pm$  10.20 months, p=0.016), and the one-year survival rate was lower (33.3% vs. 83.3%, p=0.032). There was no significant difference between the two groups in terms of the mean progression-free survival time or new functional impairment after surgery.

**CONCLUSION:** For PCNSL, patients who undergo surgical resection have a better outcome than those who undergo biopsy only, suggesting that when the tumor is located at a surgically resectable site, surgical resection should be actively chosen; when the tumor is located at a deep and unresectable site, brain biopsy should be chosen.

KEYWORDS: Primary central nervous system lymphoma, Stereotactic biopsy, Surgical resection, Chemotherapy

#### **■ INTRODUCTION**

rimary central nervous system lymphoma (PCNSL) is a rare intracranial in situ high-grade non-Hodgkin lymphoma, accounting for 1% of all non-Hodgkin lymphomas and 3% of all primary intracranial tumors, with the majority of the pathologies being diffuse large B-cell lymphoma (9). PCNSL often recurs after surgical resection and is sensitive to chemotherapy (and/or radiotherapy). Therefore, when imaging findings suggest PCNSL, the pathological diagnosis is

usually confirmed by biopsy, followed by chemotherapy (and/ or radiotherapy). This regimen has become a consensus in many neurosurgical centers, especially when the tumor is located deep in the brain tissue or in important functional areas and surgical resection is unavailable, thus generally making it the only feasible option (17,18). However, the choice of surgical resection versus biopsy is controversial when the tumor is located in a surgically resectable area or when it is large enough to cause increased intracranial pressure. In this study,

<sup>&</sup>lt;sup>1</sup>Dalian Medical University, Dalian, China

<sup>&</sup>lt;sup>2</sup>Norther Jiangsu People's Hospital, Department of Medical Research Centre, Yangzhou, China

<sup>&</sup>lt;sup>3</sup>Northern Jiangsu People's Hospital, Department of Neurosurgery, Yangzhou, China

<sup>&</sup>lt;sup>4</sup>Yangzhou University, Yangzhou, China

patients with PCNSL were taken as the research objects, and the efficacy and safety of surgical resection versus brain biopsy, combined with postoperative chemotherapy, were retrospectively analyzed, and the clinical standardized treatment protocol is discussed.

#### MATERIAL and METHODS

#### **Patient Selection**

Patients with PCNSL treated between January 2016 and January 2021 at the Department of Neurosurgery, Northern Jiangsu People's Hospital were enrolled (Date: 19.02.2019; No: 2019KY-092). The patient inclusion criteria were as follows: (I) pathologically confirmed diagnosis of PCNSL and (II) surgical procedures, including biopsy and tumor resection. The exclusion criteria were as follows: (I) refusal of further chemotherapy (and/or radiotherapy). (II) patients lost to follow-up.

#### **Recorded Variables**

The variables extracted from the medical records included general patient indicators (age and sex), imaging characteristics (number, size, and depth of the tumor), intraoperative indicators (operation time and bleeding volume), outcome indicators (1-year postoperative survival rate and imaging progressionfree survival time), and complication indicators (additional functional impairment). A deep tumor is located in important nuclear sites such as the basal ganglia, corpus callosum, or periventricular areas, whereas a superficial tumor is located in the frontal lobe, temporal lobe, parietal lobe, occipital lobe, or other superficial sites.

#### Surgery and Chemotherapy

Patients with imaging findings suggestive of PCNSL were treated with stereotactic biopsy and craniotomy resection under navigation according to the number, size, and location of the tumors. The brain biopsy procedures were as follows: According to the preoperative MRI images, a neuronavigation system was used to plan the targets and puncture paths and avoid intracerebral blood vessels and functional areas. Skull drilling and stereotactic needle biopsies were performed under general anesthesia. The craniotomy resection followed the principle of "removing as much tumor as possible without affecting the function" and obtained gross total resection or subtotal resection.

All patients received chemotherapy after the pathologic diagnosis and were treated withhigh-dose methotrexate (HD-MTX)-based chemotherapy alone.

#### Follow-up

All patients were followed up regularly until February 2022, including whether they had any new functional impairment after surgery, survival time, imaging (mainly head-enhanced MRI) for tumor growth, and follow-up treatment.

#### Statistical Analyses

The data were divided into biopsy versus resection groups according to the surgical modality, and each index was counted separately. The measurement data were expressed as means  $\pm$  the standard deviation, and the test method was the t-test. The Kaplan-Meier method was used for survival analysis and plotting of survival curves, while the log-rank method was used to compare survival between groups, and the difference was considered statistically significant at p<0.05. SPSS 26.0 statistical software was used for the data processing and analysis.

#### **■ RESULTS**

Twenty-one patients, 9 males and 12 females, with a mean age of 63.0  $\pm$  9.8 (43–76) years, were eligible for enrollment. Ten patients (47.6%) had symptoms of increased intracranial pressure and 11 patients (52.4%) had neurological localization signs. All patients underwent plain and enhanced MRI scans; 14 patients (66.7%) had isolated lesions, and seven patients had multiple lesions. Invasion of the deep brain structures was observed in 15 patients (71.4%). No surgical mortality was observed. Four patients showed improvement in their original symptoms and 17 patients had no new symptoms. The mean survival time of the patients who died during the follow-up period was  $13.9 \pm 9.8$  months (5–37 months), with a one-year survival rate of 61.9% (13/21).

The clinical data of the patients are summarized in Table I. Nine patients underwent biopsy and 11 underwent resection. There were no group differences in the baseline indices, including sex, age, isolated/multiple lesions, and tumor volume (p>0.05). There were significant differences in the tumor location (superficial/deep), with a higher proportion of deep tumors in the biopsy group (p<0.05).

There was a trend toward prolonged overall survival (Figures 1, 2) in the resection group compared with the biopsy group. For the one-year survival rate and the survival time of patients who died during the follow-up, those of the resection group were significantly higher than those of the biopsy group (p<0.05), but for the progression-free survival time, the two groups were not significantly different (p>0.05). Regarding postoperative complications, there was no significant difference between the two groups in terms of additional functional impairment (p>0.05).

#### Typical case 1

A 48-year-old male presented with headache as the primary symptom on admission. MRI revealed a right temporal lobe tumor with possible hemorrhage. The tumor was resected, and postoperative pathology confirmed PCNSL. The postoperative cranial CT showed complete resection of the tumor and was followed by a high-dose methotrexate-based combination chemotherapy regimen. After 3 courses of chemotherapy, the cranial MRI showed no tumor recurrence. The patient survived for approximately 50 months (Figure 3).

#### Typical case 2

A 56-year-old male patient was admitted with the main symptom of headache with unresponsiveness. MRI revealed a tumor in the deep right temporo-occipital lobe and posterior hippocampus. The patient was treated with high-dose

Table I: Analysis of Statistical Indicators in the Brain Biopsy and Resection Groups

	Brain biopsy with chemotherapy group (n=9)	Surgical resection with chemotherapy group (n=12)	Statistical values	p-value
Gender: Male/Female	3/6	6/6	0.737	0.470
Age (years)	59.33 ± 11.63	65.75 ± 7.50	-1.538	0.140
Single shot/multiple shot	7/2	7/5	-0.909	0.375
Superficial/Deep	4/5	11/1	2.635	0.016
Tumor volume (mL)	18.56 ± 14.76	14.53 ± 17.30	0.560	0.582
Surgery time (min)	117.78 ± 42.07	182.92 ± 37.08	-3.763	0.001
Bleeding volume (mL)	13.33 ± 6.61	170.83 ± 101.04	-4.639	0.000
New functional impairment (cases)	0	0.25 ± 0.45	-1.648	0.116
Progression-free survival time (months)	9.33 ± 6.16	16.75 ± 13.23	-1.552	0.137
Survival time of patients who died during the follow-up period (months)	6.83 ± 1.60	18.56 ± 10.20	-2.759	0.016
One-year survival rate	3/9	10/12		0.032

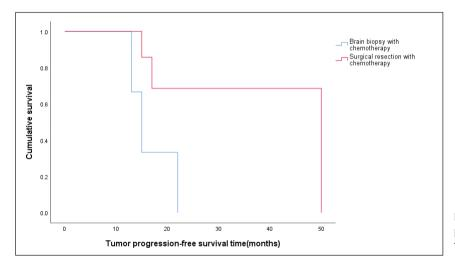

**Figure 1:** Kaplan–Meier survival curves for progression-free survival time of tumors in both treatment groups.

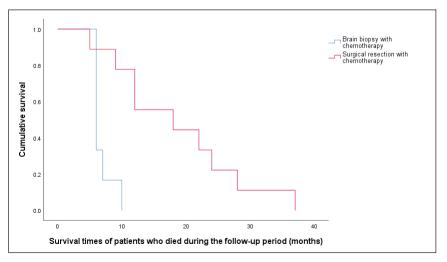

**Figure 2:** Kaplan–Meier survival curves for survival times of patients who died during the follow-up period in both treatment groups.

methotrexate combined with rituximab chemotherapy. The tumor shrank significantly after 2 months and disappeared after 5 months. The patient survived for approximately 22 months and had a good quality of life (Figure 4).

#### DISCUSSION

Primary central nervous system lymphoma (PCNSL) is characterized by rapid growth and recurrence after surgery. Compared with other primary tumors of the brain, especially gliomas, PCNSL is more sensitive to chemotherapy and radiotherapy. Therefore, the recommended first-line regimen is high-dose MTX-based chemotherapy (HD-MTX) and/or whole-brain radiotherapy (WBRT). However, there is still a lack no consensus regarding the treatment of PCNSL (2,3,8,11). Because of the high sensitivity of PCNSL to chemotherapy and radiotherapy, most doctors are of the opinion that stereotactic brain biopsy is the gold standard for confirming the diagnosis, followed by chemotherapy/radiotherapy (2,3,8,9). Surgical resection should be considered only when the tumor causes brain herniation, which is life-threatening (4.5.14). In addition, some doctors believe that although surgical resection causes brain injury and may even cause permanent functional defects, it can alleviate the symptoms of increased intracranial pressure to a certain extent and provide an opportunity for combined chemotherapy/radiotherapy, which can effectively prolong survival (6). To address these issues, we retrospectively analyzed 21 patients with PCNSL

who were divided into biopsy and resection groups according to the surgical approach. We analyzed which option was more reasonable by comparing the efficacy and safety between the two groups. The results show that the efficacy in the resection group was significantly better than that in the biopsy group. On the other hand, the proportion of patients with tumors located in deep vital functional areas was significantly higher in the biopsy group compared with the resection group, which means that resection by craniotomy was very difficult in most cases in the biopsy group. Accordingly, we propose a personalized principle for the surgical approach to PCNSL. For tumors that are superficially located and can be surgically resected without serious complications, surgical resection combined with chemotherapy should be the main treatment instead of brain biopsy combined with chemotherapy, regardless of whether there are obvious brain herniation and severe intracranial hypertension symptoms.

The incidence of PCNSL is approximately 0.44/100,000 (9), indicating that it is very rare in the clinic. The number of patients included in this study was small, which may have led to some limitations. A systematic review of the literature showed that earlier studies with small sample sizes did not show that surgical resection was superior to biopsy: however. recent studies with large sample sizes have demonstrated the benefits of surgical resection in the treatment of PCNSL (11). A study by Weller et al. (5) of 526 patients with PCNSL showed that surgical resection was associated with significantly longer

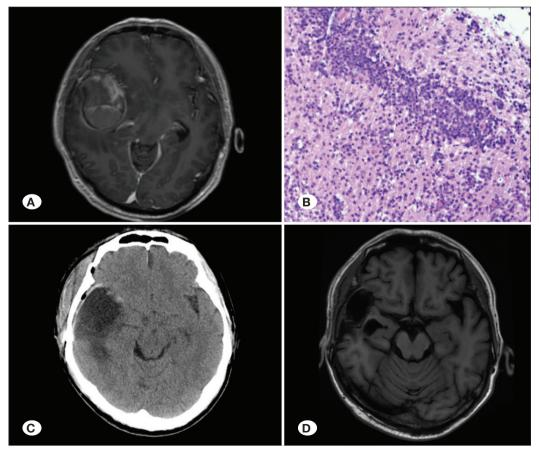

Figure 3: Case 1: male, 48 years old, patient in resection group, A) preoperative contrast-enhanced MRI suggested a possible right temporal lobe tumor with hemorrhage, and the enhancement effect was not obvious; B) pathological diagnosis

- of PCNSL;
- C) postoperative cranial CT suggested complete resection of the tumor:
- D) cranial MRI reviewed after three courses of chemotherapy suggested the formation of softening foci, and no tumor recurrence was seen.

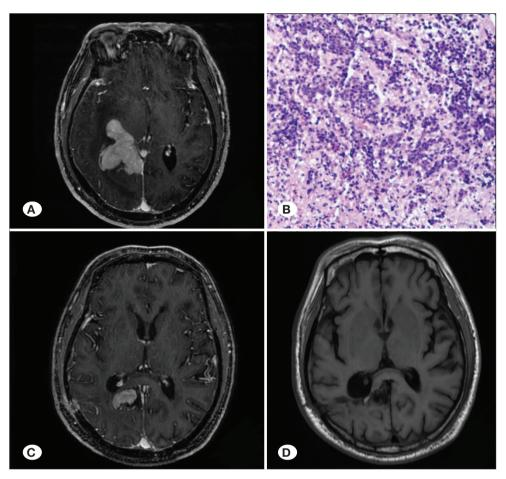

Figure 4: Case 2: male, 56 years old, patient in the biopsy group. A) preoperative MRI revealed a deep right temporo-occipital lobe and posterior hippocampal tumor with significant enhancement effect; B) pathological diagnosis of PCNSL; C) significant tumor reduction after two courses of chemotherapy; D) complete disappearance of tumor after six courses of chemotherapy.

progression-free survival and overall survival than biopsy alone and that total tumor resection was associated with longer overall survival than subtotal resection and biopsy. A retrospective analysis of 248 patients also demonstrated a longer one-year survival rate for complete surgical resection than for brain biopsy (1). Yang Chuanwei et al. (13) analyzed 4812 PCNSL patients with PCNSL in the SEER database and concluded that surgical resection might improve the prognosis of some patients with PCNSL, and chemotherapy might prolong survival in patients with tumor resection. A 14-year retrospective single-center study of 167 Chinese patients with PCNSL also showed that surgical resection and postoperative combination therapy with HD-MTX chemotherapy were beneficial for prolonging survival (15).

In the 21 patients with PCNSL in our hospital, the survival time after surgical resection combined with chemotherapy was significantly longer than that after brain biopsy combined with chemotherapy, which may be related to the tumor site. The tumors in the surgical resection group were mostly located in the frontal, temporal, and other superficial lobes, which were relatively easy to operate on, could effectively

reduce the intracranial pressure of patients after surgery, and provided opportunities for postoperative chemotherapy (6). In contrast, the tumors in the brain biopsy group were mostly located deep in important functional areas, such as the basal ganglia and thalamus. Brain biopsy did not remove the lesions, and the tumors remained after surgery. Although combined chemotherapy could reduce the tumor volume to a certain extent, tumors can increase rapidly during the interchemotherapy period, which might affect the brainstem and other key parts, thereby exacerbating the disease and even leading to death (16).

#### CONCLUSION

With the development of modern neurosurgical technologies and the skills of neurosurgeons, tumor resection has become relatively proficient and safe. Personalized principles should be followed for PCNSL. When tumors are located at a surgically resectable site, a brain biopsy should not be selected arbitrarily; instead, surgical resection should be actively selected. When the tumor site is deep and surgical resection is difficult, brain biopsy could be an option.

#### **AUTHORSHIP CONTRIBUTION**

Study conception and design: CW Data collection: YZ, ZW, DW

Analysis and interpretation of results: YZ, ZW

Draft manuscript preparation: YW, ZW Critical revision of the article: YW, ZW

Other (study supervision, fundings, materials, etc...): DW, BY, JW,

SH, WZ

All authors (YZ, ZW, DW, BY, JW, SH, WZ, CW) reviewed the results and approved the final version of the manuscript.

#### REFERENCES

- 1. Bataille B, Delwail V, Menet E, Vandermarcq P, Ingrand P, Wager M, Guy G, Lapierre F: Primary intracerebral malignant lymphoma: Report of 248 cases. J Neurosurg 92:261-266, 2000
- 2. Fox CP, Phillips EH, Smith J, Linton K, Gallop-Evans E, Hemmaway C, Auer DP, Fuller C, Davies AJ, McKay P, Cwynarski K: Guidelines for the diagnosis and management of primary central nervous system diffuse large B-cell lymphoma. Br J Haematol 184:348-363, 2019
- 3. Han CH, Batchelor TT: Diagnosis and management of primary central nervous system lymphoma. Cancer 123:4314-4324, 2017
- 4. Hoang-Xuan K, Bessell E, Bromberg J, Hottinger AF, Preusser M, Rudà R, Schlegel U, Siegal T, Soussain C, Abacioglu U, Cassoux N, Deckert M, Dirven CMF, Ferreri AJM, Graus F, Henriksson R, Herrlinger U, Taphoorn M, Soffietti R, Weller M: European Association for Neuro-Oncology Task Force on Primary CNS Lymphoma. Diagnosis and treatment of primary CNS lymphoma in immunocompetent patients: Guidelines from the European Association for Neuro-Oncology, Lancet Oncol 16: e322-e332, 2015
- 5. Labak CM, Holdhoff M, Bettegowda C, Gallia GL, Lim M, Weingart JD, Mukherjee D: Surgical resection for primary central nervous system lymphoma: A systematic review. World Neurosurg 126: e1436-e1448, 2019
- 6. Li MS, Luo L, Fu C, Gao N, Dou CW, Wang T, Li YX: Selection of targeted biopsy versus surgery and combination therapy for primary brain lymphoma. Inner Mongolia Medical J 40:1281-1284, 2008

- 7. Löw S, Batchelor TT: Primary central nervous system lymphoma. Semin Neurol 38:86-94, 2018
- 8. Marcus R, Hodson D, Coupland S, Hou L, Liu T, Zhu H: Guidelines for the diagnosis and treatment of primary central nervous system lymphoma and primary intraocular lymphoma in adults. International Journal of Blood Transfusion and Hematology 31:570-575, 2008
- Ostrom QT, Patil N, Cioffi G, Waite K, Kruchko C, Barnholtz-Sloan JS: CBTRUS statistical report: Primary brain and other central nervous system tumours diagnosed in the United States in 2013-2017. Neuro Oncol 22: iv1-iv96, 2020
- 10. Pan LS, Xu BN, Shang AJ, Zhang YZ, Yu XG, Zhou DB: The diagnosis and treatment in primary central nervous system lymphama (PCNSL). Chinese J Neurosurg 24:808-810, 2008
- 11. Sinicrope K, Batchelor T: Primary central nervous system lymphoma. Neurol Clin 36:517-532, 2018
- 12. Weller M, Martus P, Roth P, Thiel E, Korfel A: German PCNSL Study Group: Surgery for primary CNS lymphoma? Challenging a paradigm. Neuro Oncol 14:1481-1484, 2012
- 13. Yang C, Ren X, Jiang H, Liu M, Zhao X, Zhu Q, Cui Y, Lin S: Efficacy analysis of different treatments for primary central nervous system lymphoma based on SEER database. Chinese Journal of Surgery 59:52-58, 2021
- 14. You N, Liu Y, Zhang JS, Zhang J: Diagnosis and treatment of primary central nervous system lymphoma. Chinese Journal of Microinvasive Neurosurgery 25:379-382, 2020
- 15. Yuan XG, Huang YR, Yu T, Xu Y, Liang Y, Zhang XH, Sun CR, Zhao XY: Primary central nervous system lymphoma in China: A single-centre retrospective analysis of 167 cases. Ann Hematol 99:93-104, 2020
- 16. Yun J, Yang J, Cloney M, Mehta A, Singh S, Iwamoto FM, Neugut AI, Sonabend AM: Assessing the safety of craniotomy for resection of primary central nervous system lymphoma: A nationwide inpatient sample analysis. Front Neurol 8:478, 2017
- 17. Zhou D, Zhang Y: Current status and progress in the diagnosis and treatment of primary central nervous system lymphoma. Journal of Shandong University (Medical Edition) 57:31-39, 2019
- 18. Zhu J: How I treat primary central nervous system lymphoma. Zhonghua Xue Ye Xue Za Zhi 39:372-375, 2018