# Multiple Tumours Of The Central Nervous System (CNS): Two Cases

Ömer İyigün, Zeki Şekerci, Alparslan Şenel, Cengiz Çokluk, Mehmet Kocabaş, Sancar Barış, Cemil Rakunt, Fahrettin Çelik, Bedri Kandemir

Ondokuz Mayıs University, Faculty of Medicine, Department of Neurosurgery (Öİ, ZŞ, AŞ, MK, CÇ, CR, FÇ) And Pathology (SB, BK). Samsun-Turkey

**Abstract**: Multiple tumours of the CNS are relatively rare and almost half are accompanied by von Recklinghausen's disease.

In this report two cases of multiple tumours of the CNS without von Recklinghausen's disease are presented. Case 1 had five CNS tumours (two intracranial meningiomas at different sites, two spinal meningiomas, one spinal ependymoma) Case 2 had two spinal tumours with different histological differentiation [thoracic spinal

meningioma (Th3-Th4), and a ganglioneuroma arising from the first sacral root (S1)].

These tumours were diagnosed by myelography and computed tomography (CT), and all were removed by microsurgery.

The etiology and pathogenesis of multiple tumours of the CNS are discussed in the light of pertinent literature.

Key Words: Central nervous system, Multiple tumours.

The overall incidence of multiple tumours of the CNS is low. In the absence of neurofibromatosis, the coexistence of spinal and cranial meningiomas are distinctly uncommon, i.e. less than 1% of all meningiomas (4, 11, 15). The combination of two primary neuroepithelial tumours, e.g., meningioma + ependymoma, meningioma + ganglioneuroma is an uncommon coincidence.

The first case of multiple cerebral meningiomas was described by Anfimow and Blumenau in 1889 (2). The term ''multiple meningiomas'' was defined by Cushing and Eisenhardt in 1938 (6).

Multiple tumours reviewed in world literature were found to have a mean frequency of 2.4%, but only a few cases of cerebral and spinal meningiomas in the same patient have been described (3, 7, 10, 17).

# Case reports

## Case 1:

A 15-year-old girl was admitted in December 1992 complaining of headache and weakness of the lower extremities.

Cranial CT investigation disclosed two masses at the left pontocerebellar angle (PCA) and left parietal convexity (Figures 1, 2).

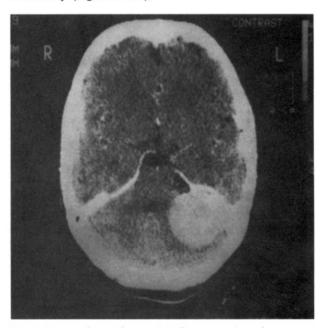

Fig. 1 : A mass shows characteristic homogeneous enhancement and a well-circumscribed margin at the cerebellopontine angle.

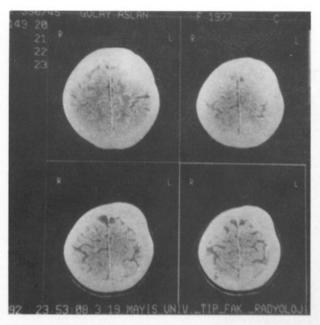

Fig. 2: Small mass at the left parietal convexity.

At the first operation occipital and suboccipital craniotomy was performed and both tumours were removed.

Histological examination of these two tumours was reported as psammomatous meningioma. There was no complication postaperatively. For explanation of the tetraparesis lumbar myelography was performed which showed a complete block of the contrast medium at thoracic level (Th11) and an intradural defect at lumbar 2 (Figure 3).

Th 10-11 and L2 laminectomies were performed and two independent intradural, extramedullary tumours were removed by microsurgery.

The histology of these tumours was identical with the cerebral meningiomas removed one week before.

A week after the second operation quadriplegia developed and a total block at Th2 level was disclosed by myelography (Figure 4). C5—Th2 laminectomies were performed and an intramedullary mass extending from Th2 to C5 was removed completely. Histological examination disclosed an ependymoma.

The postoperative course was uneventful and the patient was referred to a rehabilitation centre.

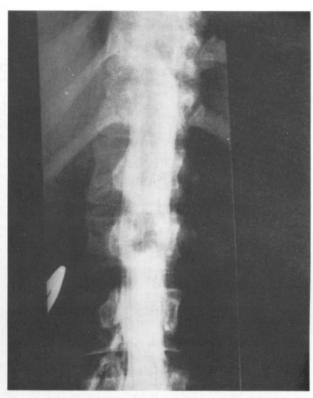

Fig. 3: Myelography disclosed a complete block at Th11 and intradural defect at L2.

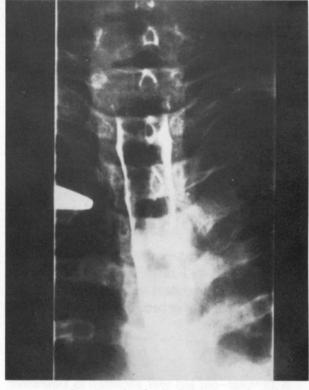

Fig. 4: Control myelography after the first operation showed a total block at Th2.

## Case 2:

A 63-years—old women was admitted in May 1990 with low back and right leg pain. Myelography disclosed a typical filling defect at the right sacral 1 (S1) level(Figure 5). and lumbar disc hernia was diagnosed. The patient underwent an operation with a diagnosis of preoperative lumbar disc disease. A fusiform mass observed at this level, with no associated pathology in the disc space was removed.

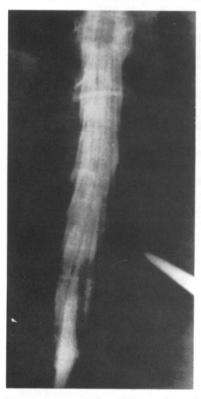

Fig. 5: A typical filling defect at the right S1 level.

Histological examination showed ganglioneuroma (Figure 6). The patient subsequently developed rapid weakness and numbness in both legs. A second myelography was performed. This disclosed a complete block consistent with an intradural spinal mass at Th3 (Figure 7). At operation a large intradural tumour was removed. Morphological examination showed meningioma (Figure 8). The postoperative course was normal. One month later, the patient was discharged symptom free and has had no other complaints since.

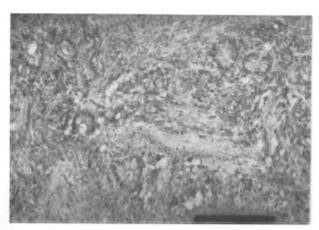

Fig. 6: Ganglioneuroma (x200 haematoxylin and eosin).

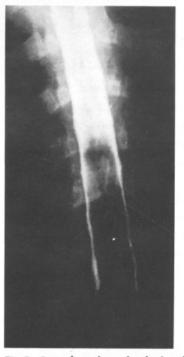

Fig. 7: Second myelography disclosed a complete block at Th3.

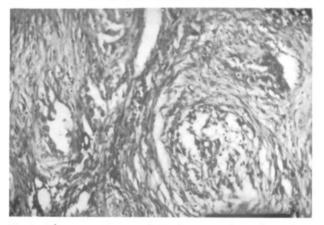

Fig. 8: Fibrous meningioma (x200, haematoxylin and eosin).

## DISCUSSION

Multiple tumours of the CNS are relatively rare and account for only 1. 2 to 9. 5% of all spinal tumours (13). Since the introduction of CT scanning, frequencies of multiple meningiomas, ranging between 5. 9% and 10. 5%, have been reported (2, 11, 12). Since the era of CT, the rate of diagnosis of these tumours increased substantially to 8%, 9% and 12% respectively (1, 5, 11, 15).

Several theories have been proposed to explain the aetiology and pathogenesis of multiple CNS meningiomas.

- -Spontaneous or surgical blood-borne spread.
- -Spontaneous or surgical spread via the cerebrospinal fluid and,
  - Multicentricitiy of dural foci (1, 11, 14,).

Spontaneous dissemination via blood or cerebrospinal fluid was unlikely in our cases as the tumours were histologically benign and, seeding after surgery was impossible, because all were observed at same time and there was a short interval between operations.

In the literature, half of the multiple CNS tumours are accompanied by von Recklinghausen's disease and most are meningioma (7, 8). But in our cases there was no sign of von Recklinghausen's disease.

Multiple spinal cord meningiomas are less in frequency and constitute 2 to 3.5 % of all spinal meningiomas.

The frequency of multiple intracranial meningioma is 3% to 10% of all meningiomas (11, 16). Only a few cases of cerebral and spinal meningiomas coexisting in the same patient have been described and their histological type may be essentially the same or different (7, 17).

The histological type of multiple spinal tumours is usually the same (7, 8, 9). Only 22 cases of different histological types have been reported and they were associated with von Recklinghausen's disease.

During the investigation of cranial and spinal masses, the multiplicity of CNS tumors must be kept in mind. The development of neuroradiological

techniques (particularly CT and MR) has led to an increase in the frequency of multiple tumours detected simultaneously.

Correspondence : Ömer İyigün Ondokuz Mayıs Üniversitesi Tıp Fakültesi. Nöroşirürji Ana Bilim Dalı Samsun-Turkey

## REFERENCES

- Andriolli GC, Rigobello L, Iob I, Casentini L: Multiple meningiomas. Neurochirurgia 24: 67–69, 1981
- Anfimow J. Blumenau L: Ein Fall multipler Geschwülste in der Schadelhöle. Neurol Zentralbl Bd 8: 585, 1889
- Arseni C, Dimutrescu IL, Carp N: Orbital, sphenoidal ridge and spinal meningiomas occuring in one patient. Neurochirurgia 27: 86–88, 1984
- 4. Barton L. Guthrie: Comment. Neurosurgery 25: 450, 1989.
- Borovich B, Doron Y: Recurrence of intracranial meningiomas: the role played by regional multicentricity. J Neurosurg 64: 58— 63. 1986
- Cushing H. Eisenhardt: Meningiomas: Their Classification. Regional Behaviour. Life History and Surgical End Results. Springfield II. Charles C Thomas 1938
- Distelmaier P. Lins E. Kolberg T: Multiple meningiomas. Two patients with spinal and an intracranial meningioma. Radiological diagnosis. Neurochirurgia 19: 114–117, 1976
- Edward K, Eugeny S, Vladimir M: Cerebral and two spinal meningiomas removed from the same patient: Case report. Neurosurgery 25: 447

  –450, 1989
- Geuna E, Pappada G, Regalia F, Arrigoni M: Multiple meningiomas. Report of nine cases. Acta Neurochir 68: 33–43 1983
- Harish Z, Schiffer J, Rapp A, Reif RM: Intracranial and spinal multiple meningioma appearing after an interval of 22 years. Neurochirurgia 28: 25–27, 1985
- Lusins JO.Nakagawa H: Multiple meningiomas evaluated by computed tomography. Neurosurgery 9: 137–141, 1981
- Nahser HC, Grote W, Lohr E, Gerhard L: Multiple meningiomas. Clinical and computed tomographic observations. Neuroradiology 21: 259–263, 1981
- Nishi S. Hanakita J. Suwa H. Ohta F. Sakaida H: Multiple spinal neurinomas without Von Recklinghausen's disease: Report of three cases. No Shinkei Geka 17 (10): 953–957. 1989
- Sakaida H, Hanakita S, Suwa H, Nagayasu S, Nishi S, Ohta F: Two cases of Von Recklinghausen's disease with multiple brain and spinal tumors. No Shinkei Geka 20 (1): 51–56 1992
- Sheehy JP. Crockard HA: Multiple meningiomas: along term review. J Neurosurg 59: 1–5. 1983
- Wood MW, White RJ. Kernohan JW: One hundred intracranial meningiomas found incidentally at necropsy. J Neuropathol Exp Neurol 16: 337-340, 1957
- Zervas NT. Shintani A. Kallah B. Berry RG: Multiple meningiomas occupying separate neuroaxial compartments. case report. J Neurosurg 33: 216–220, 1970